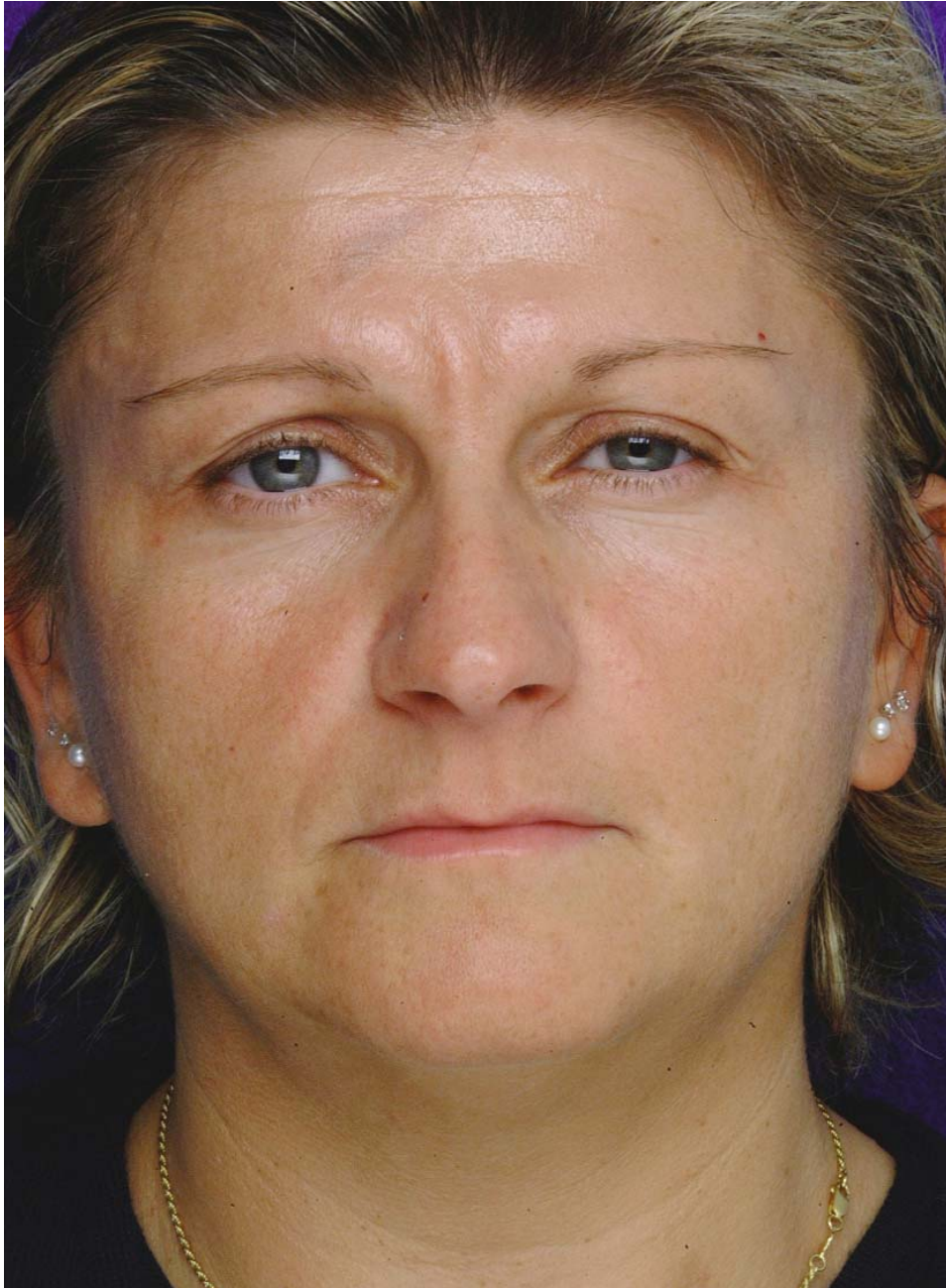
Clinical case n° 8
Fig. 8-01 frontal view



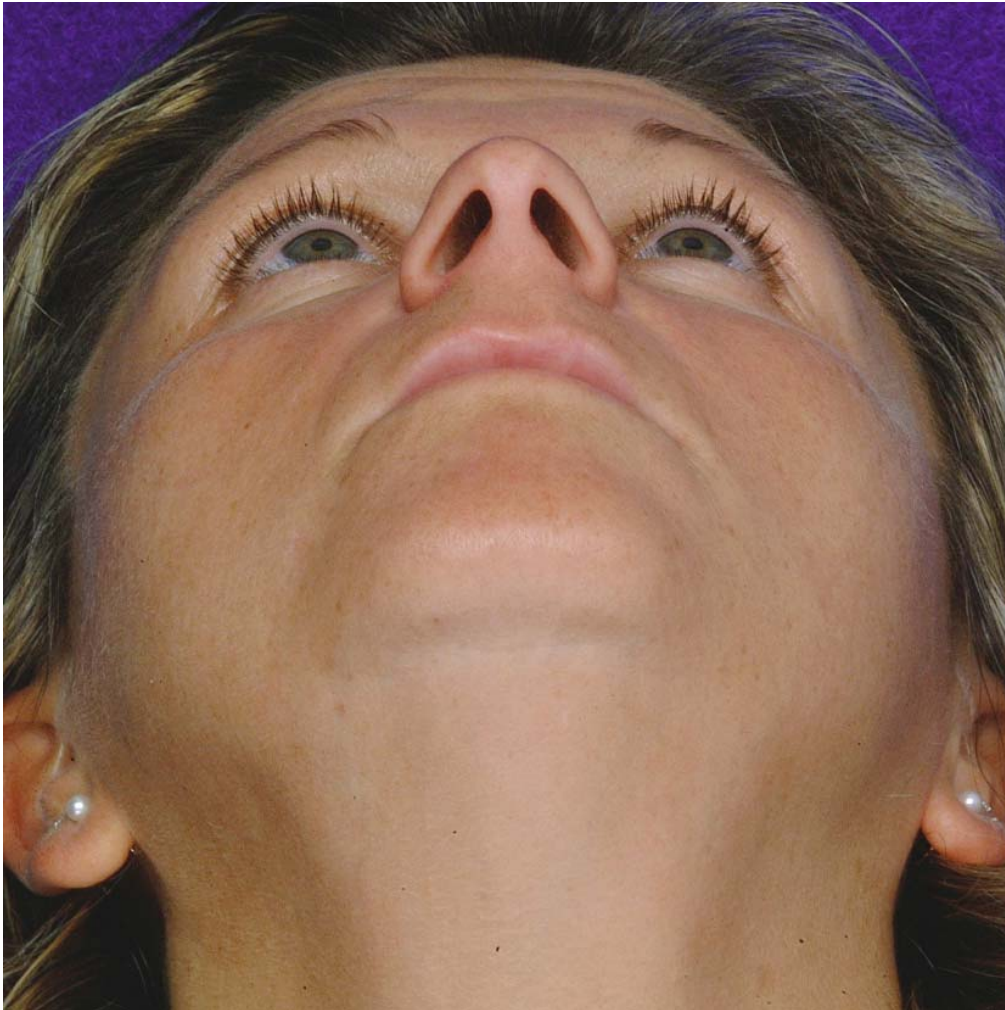

Clinical case n° 8
Fig. 8-02 basal view



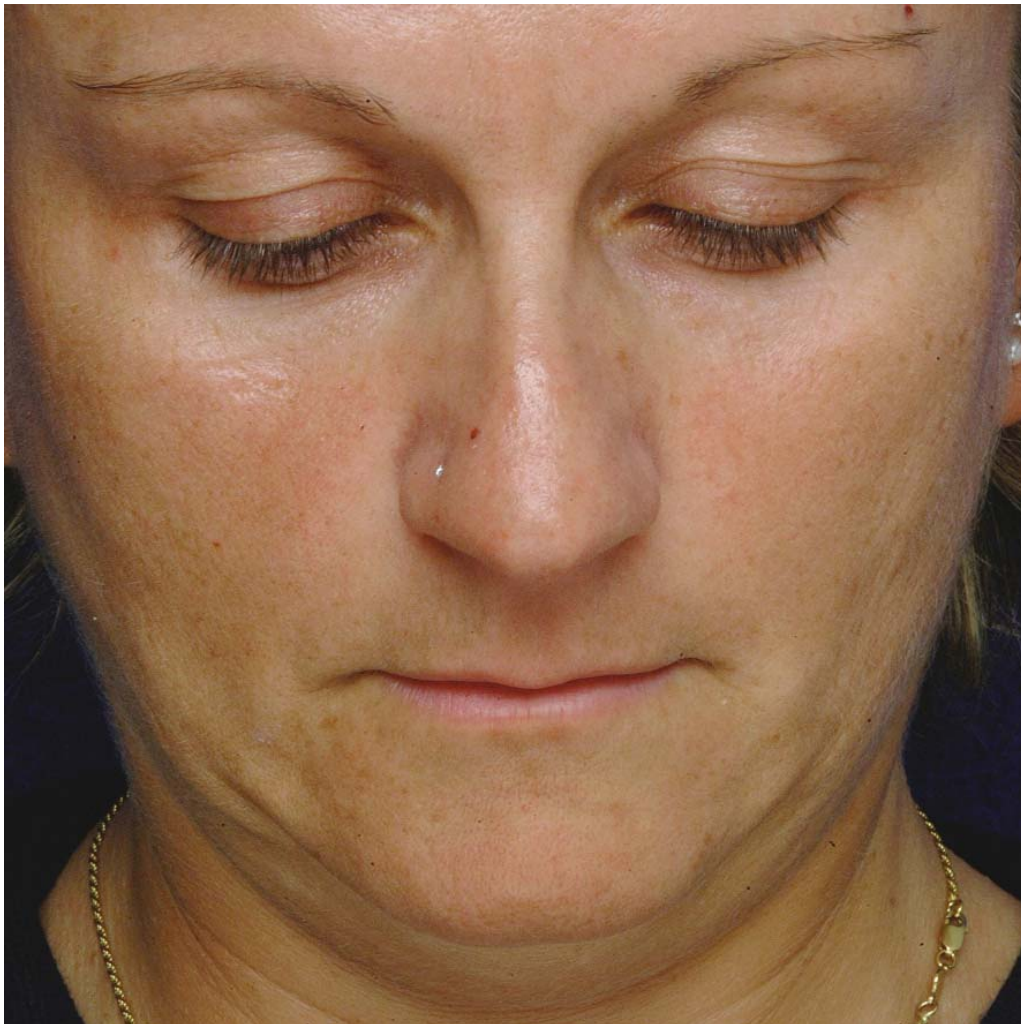

Clinical case n° 8
Fig. 8-03 face down view



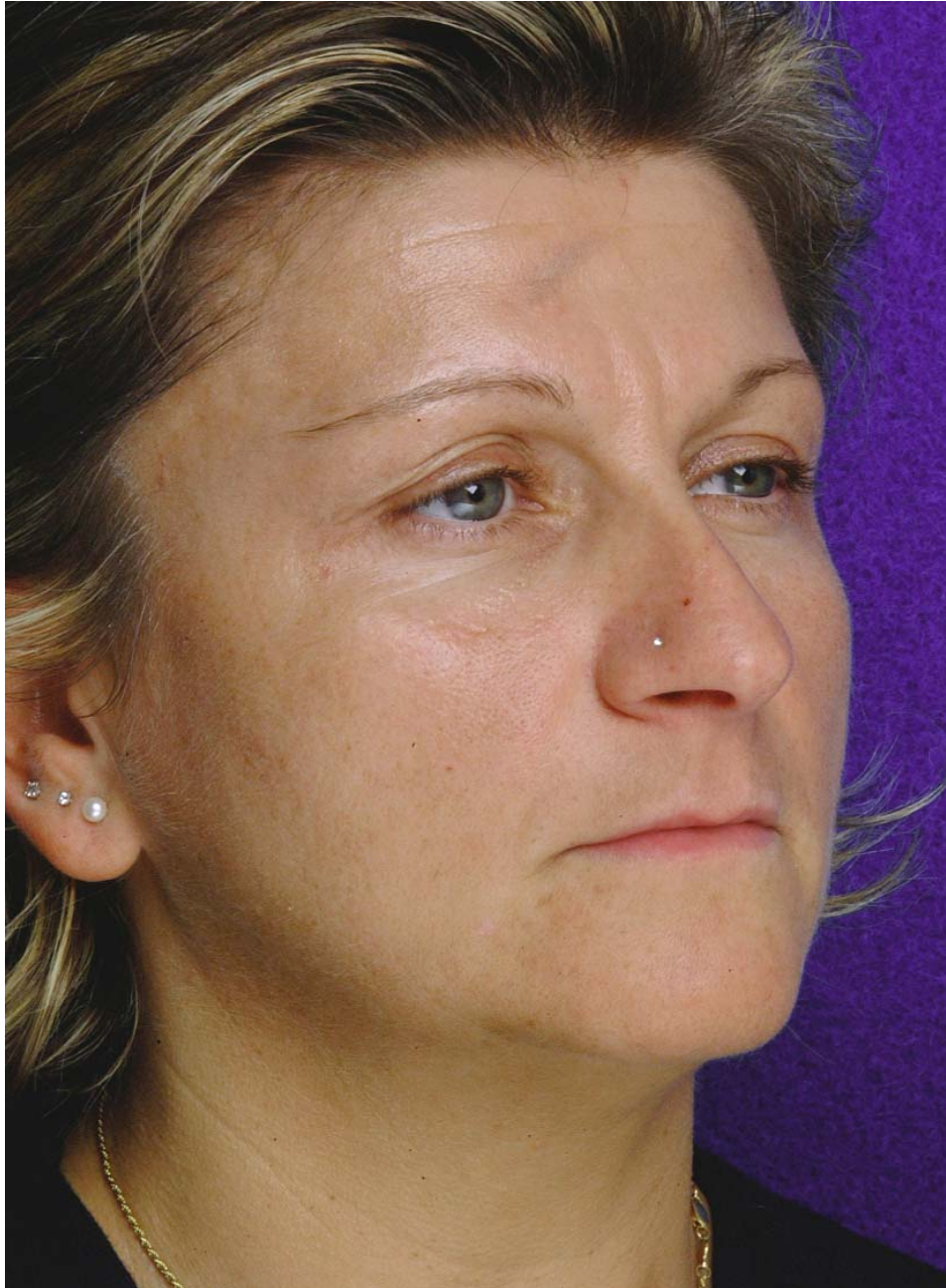

Clinical case n° 8
Fig. 8-04 oblique right view



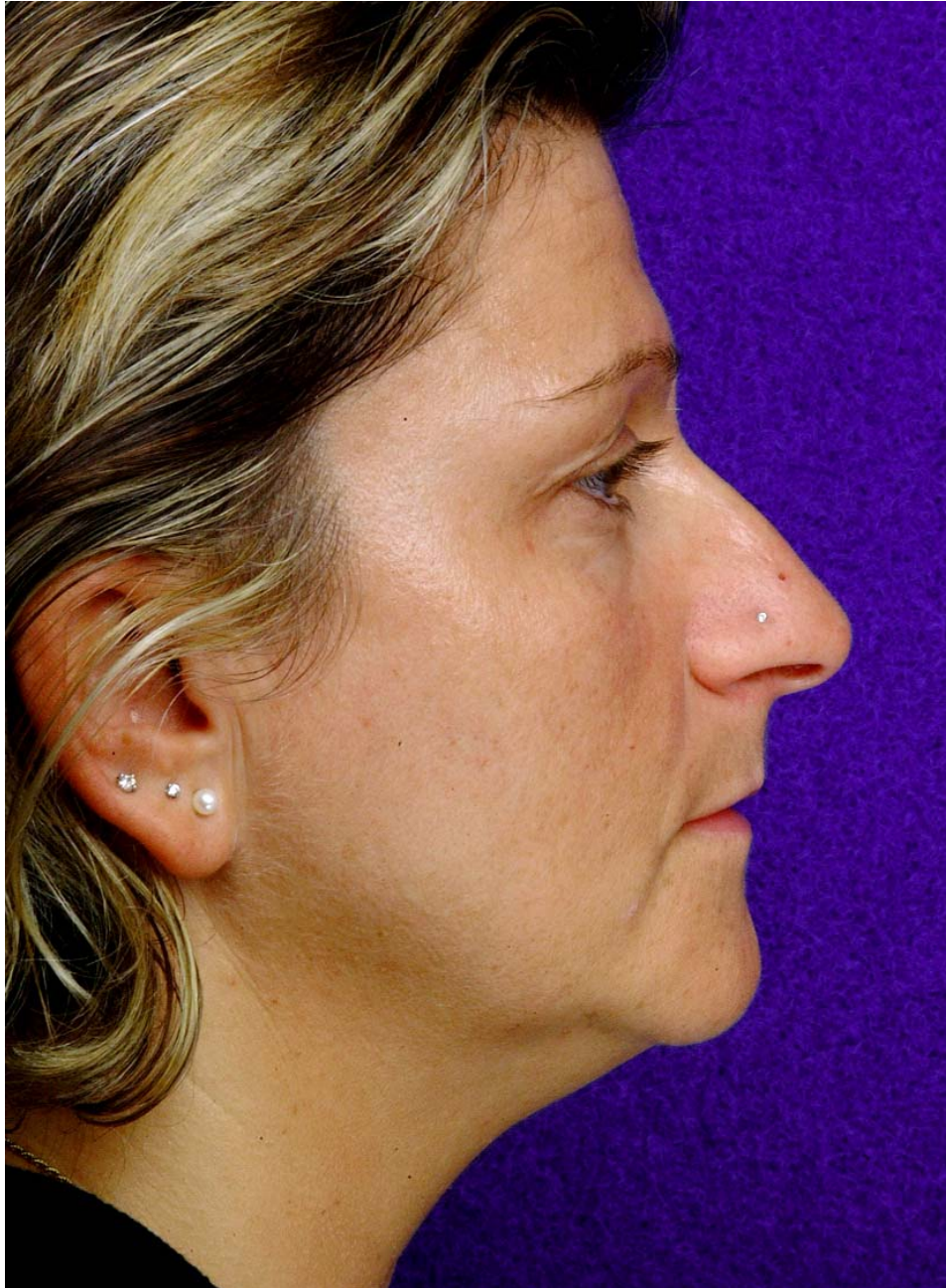

Clinical case n° 8
Fig. 8-05 profile view



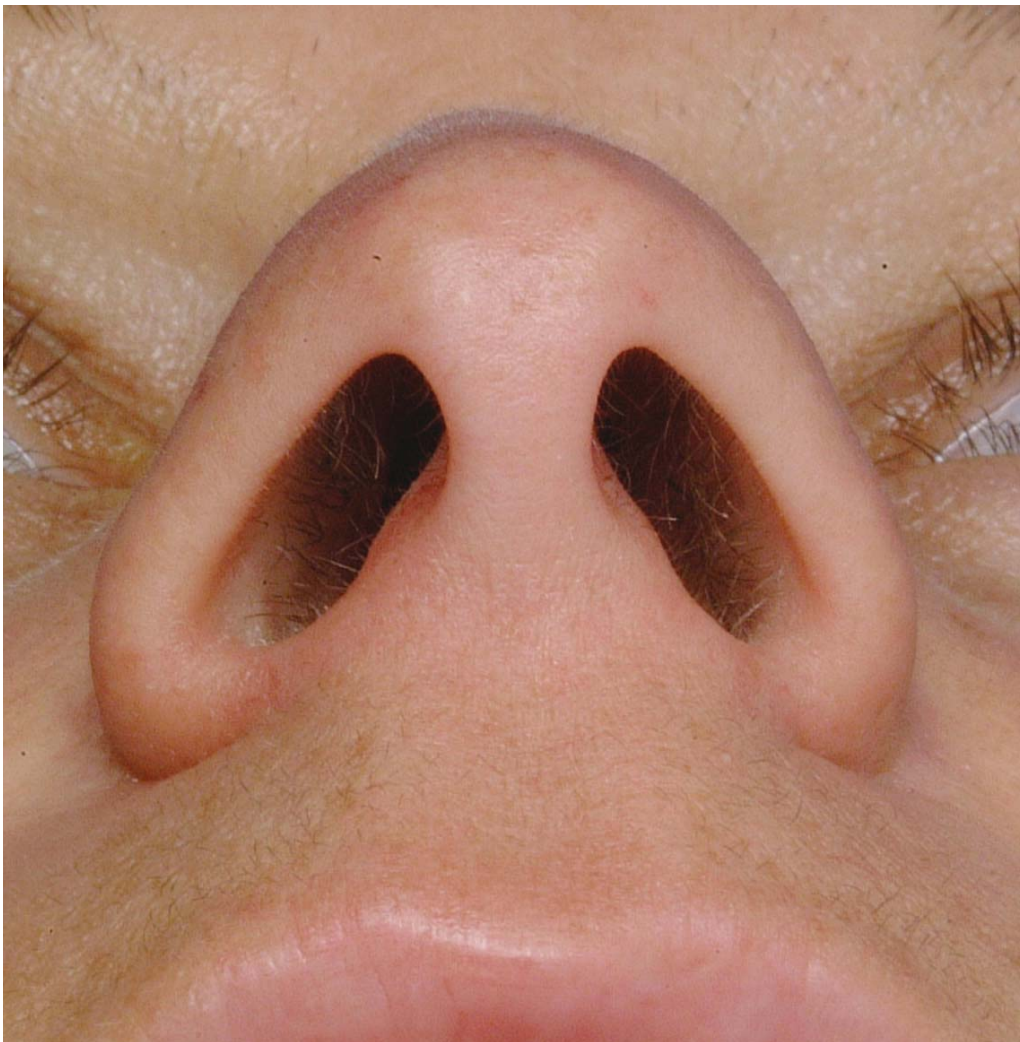

Clinical case n° 8
Fig. 8-06 nasal base view



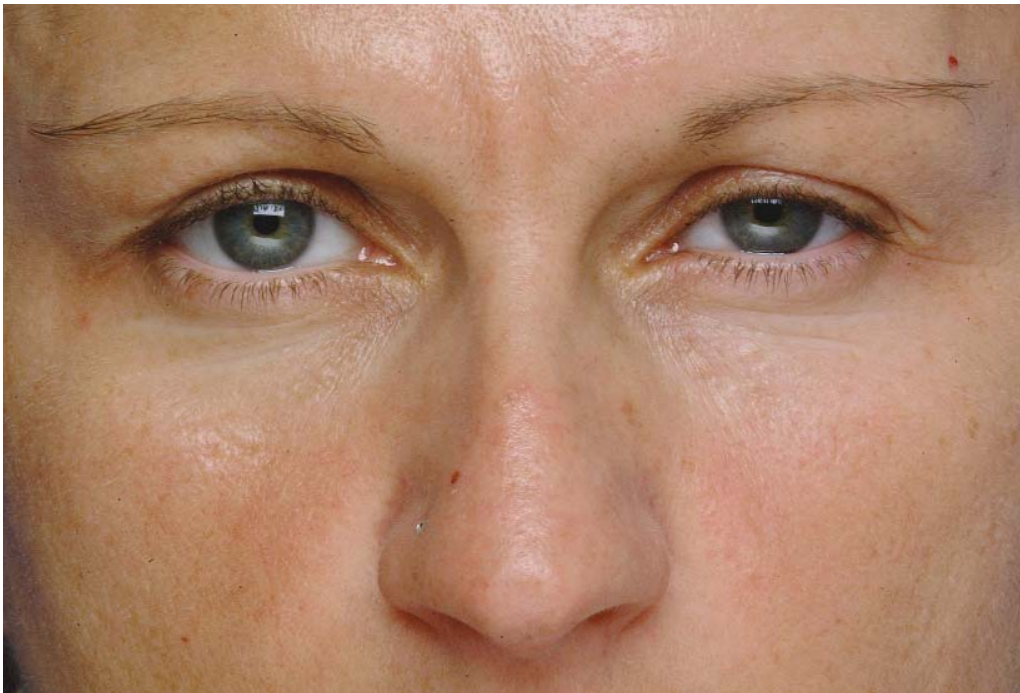

Clinical case n° 8
Fig. 8-07 eye frontal view



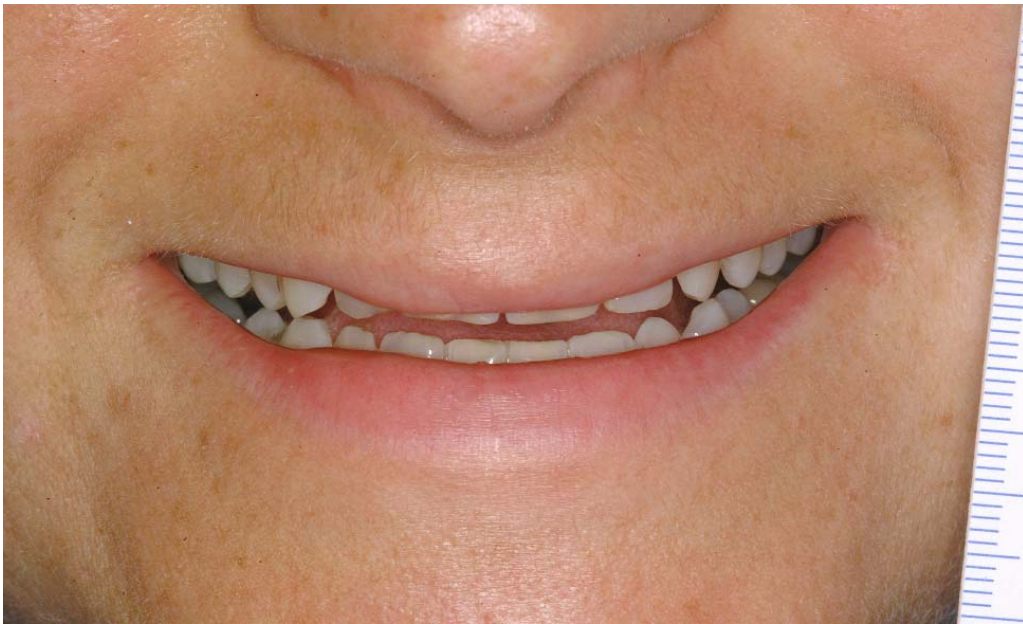

Clinical case n° 8
Fig. 8-08 posed smile



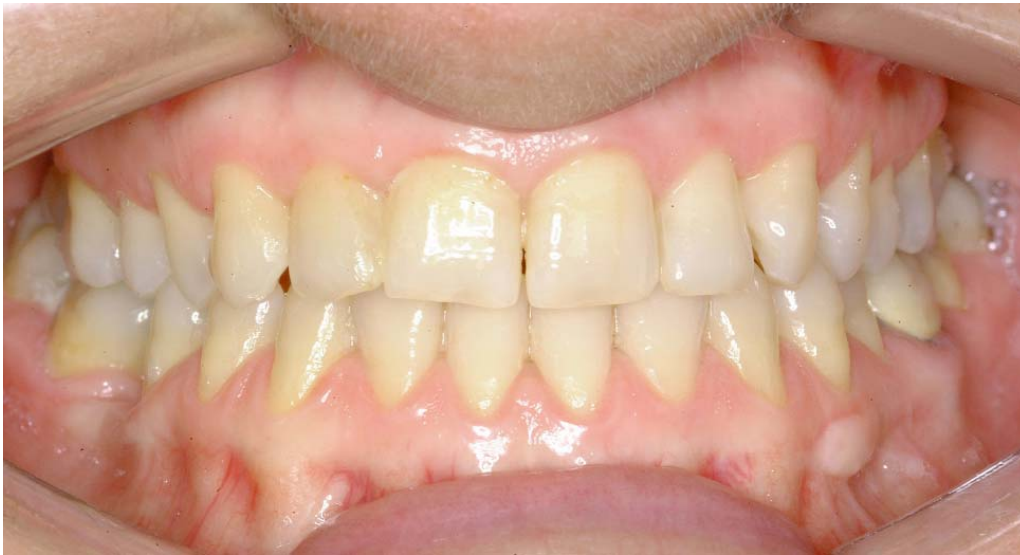

Clinical case n° 8
Fig. 8-09 intraoral



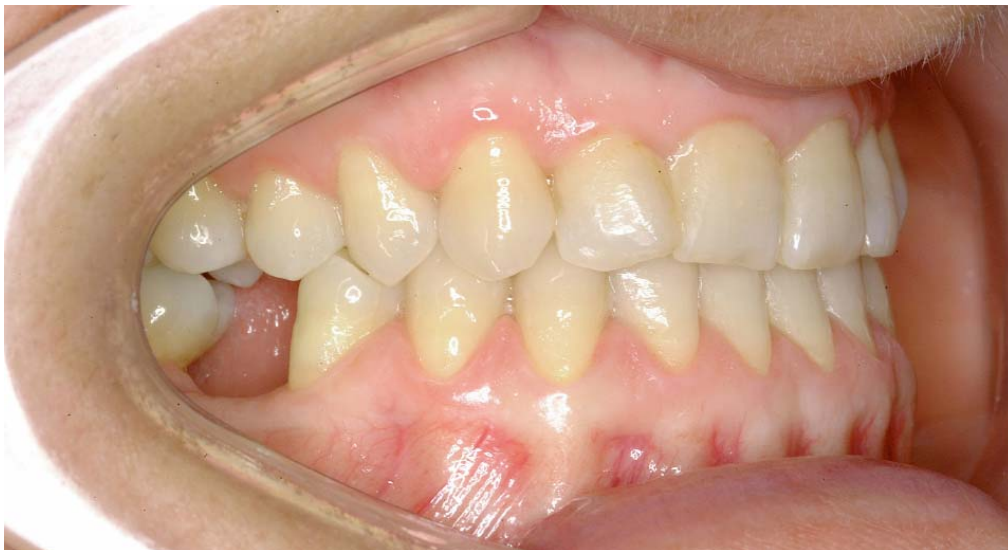

Clinical case n° 8
Fig. 8-10 intraoral